A. Khalil

Patiente âgée de 72 ans

Hémoptysie de faible abondance



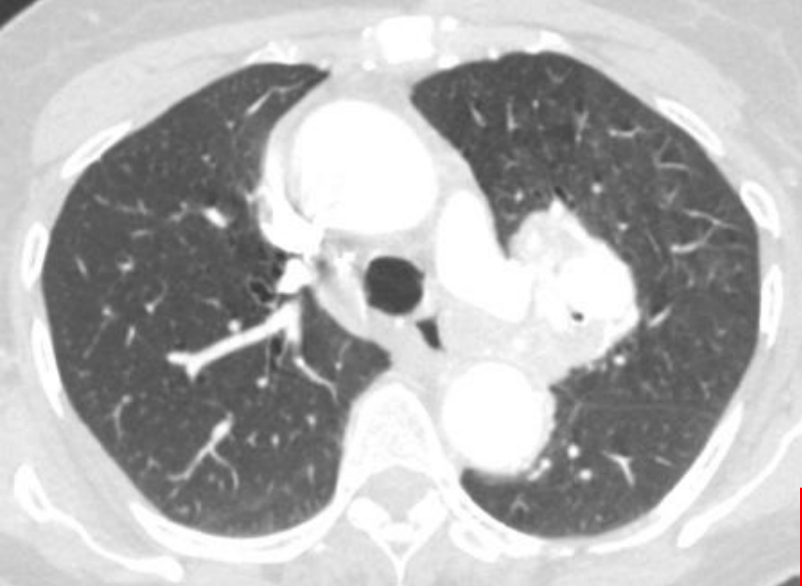

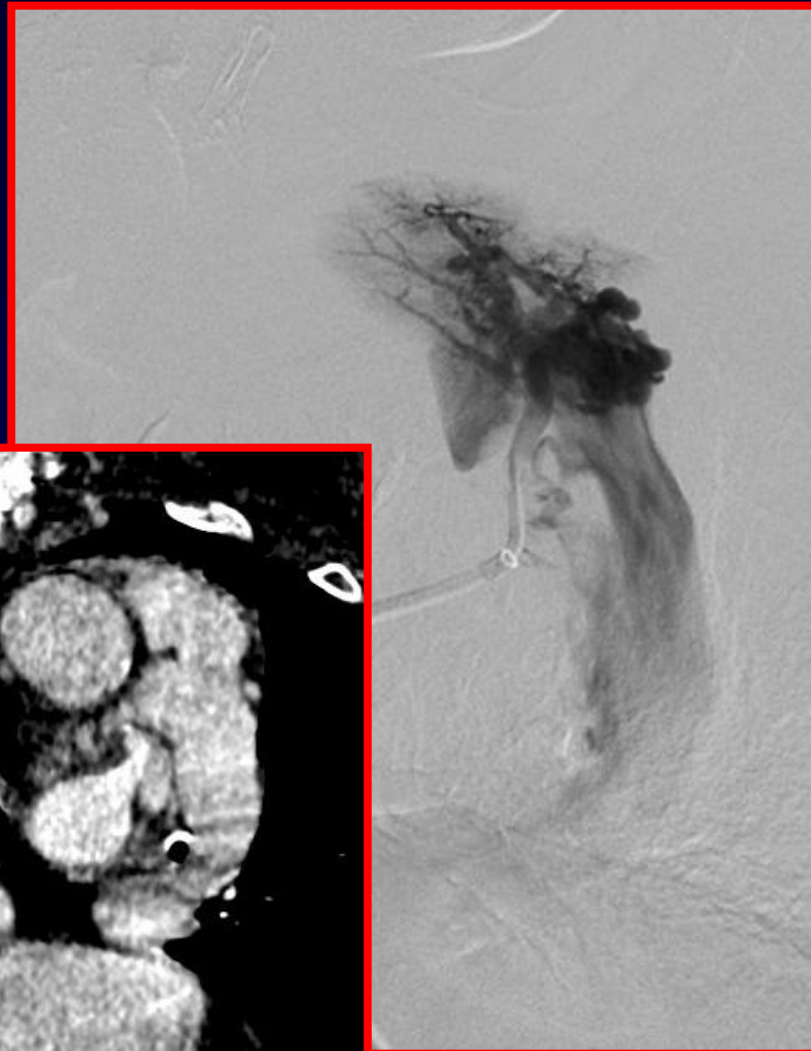

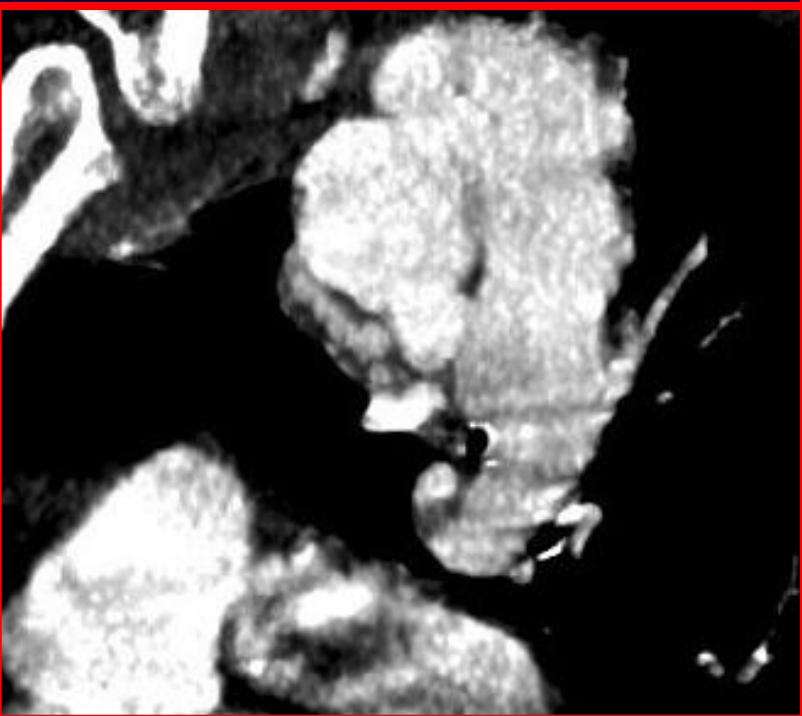

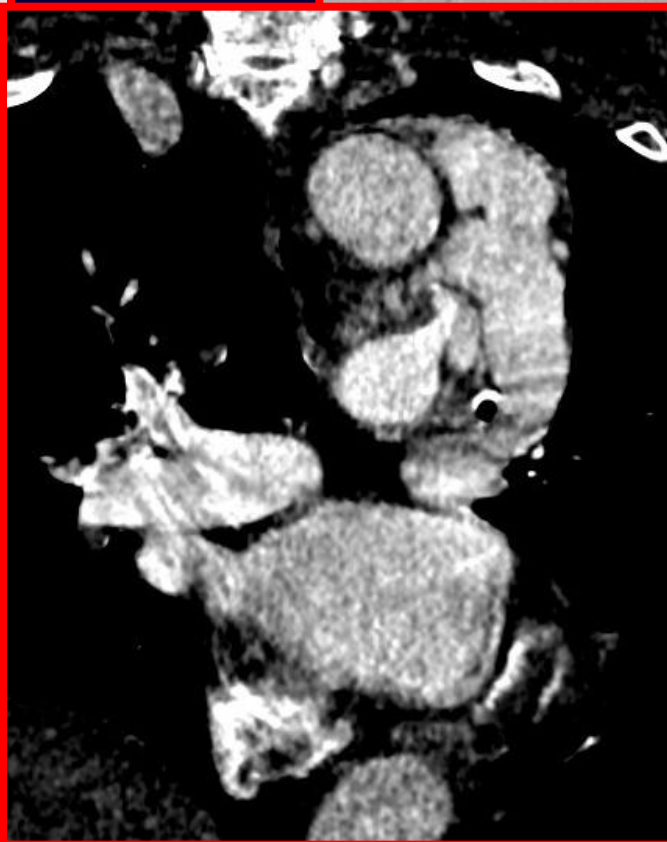

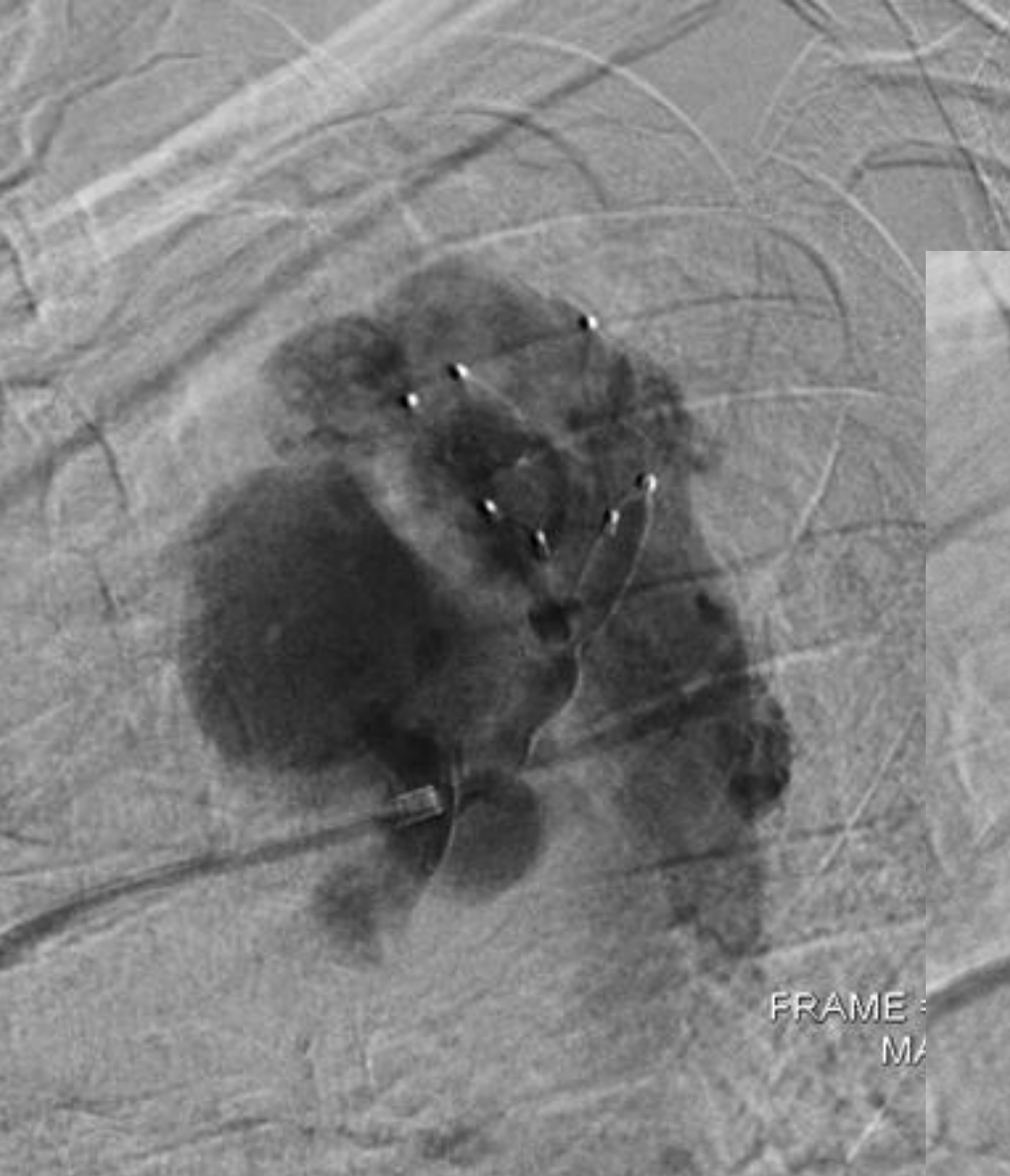

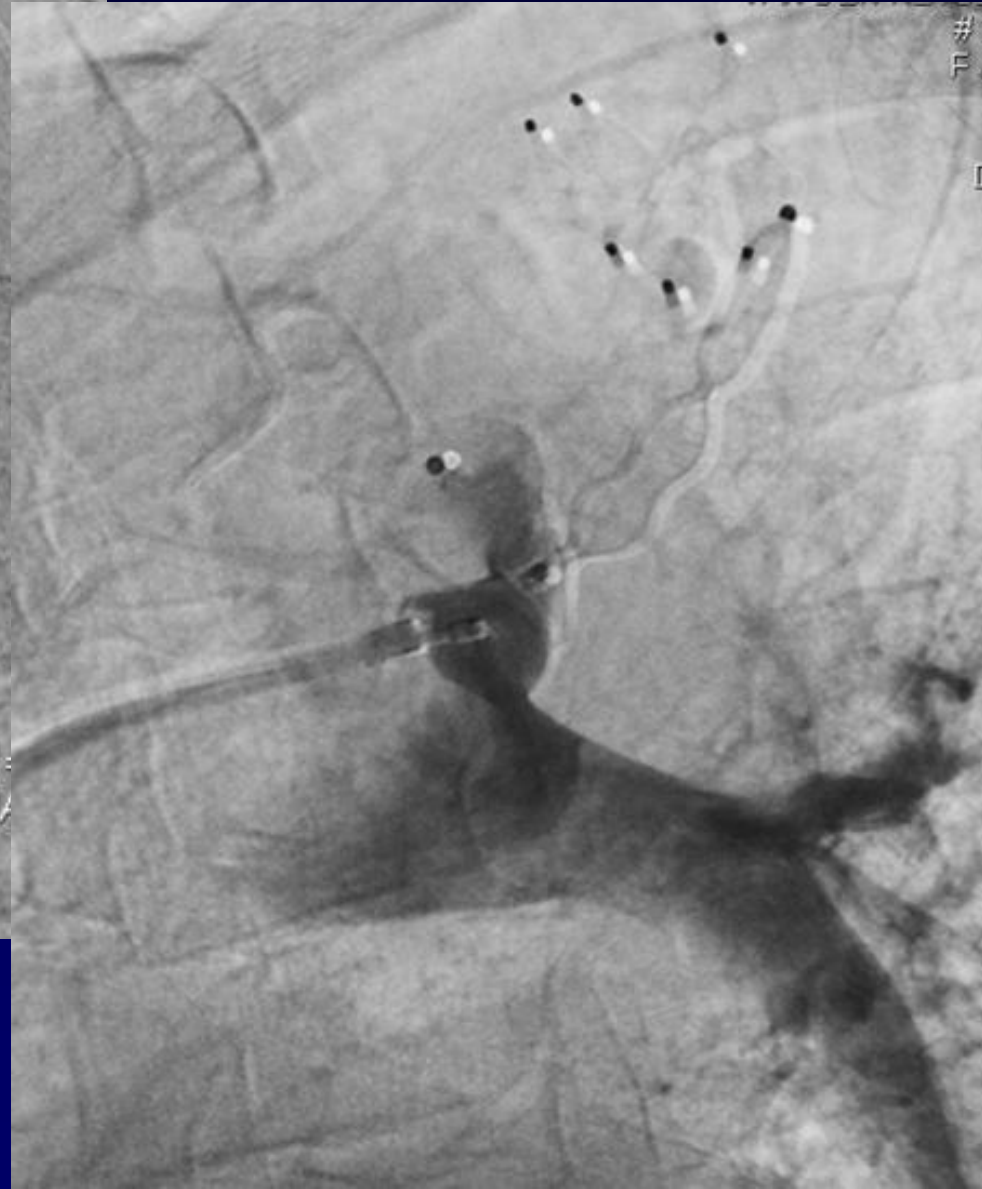

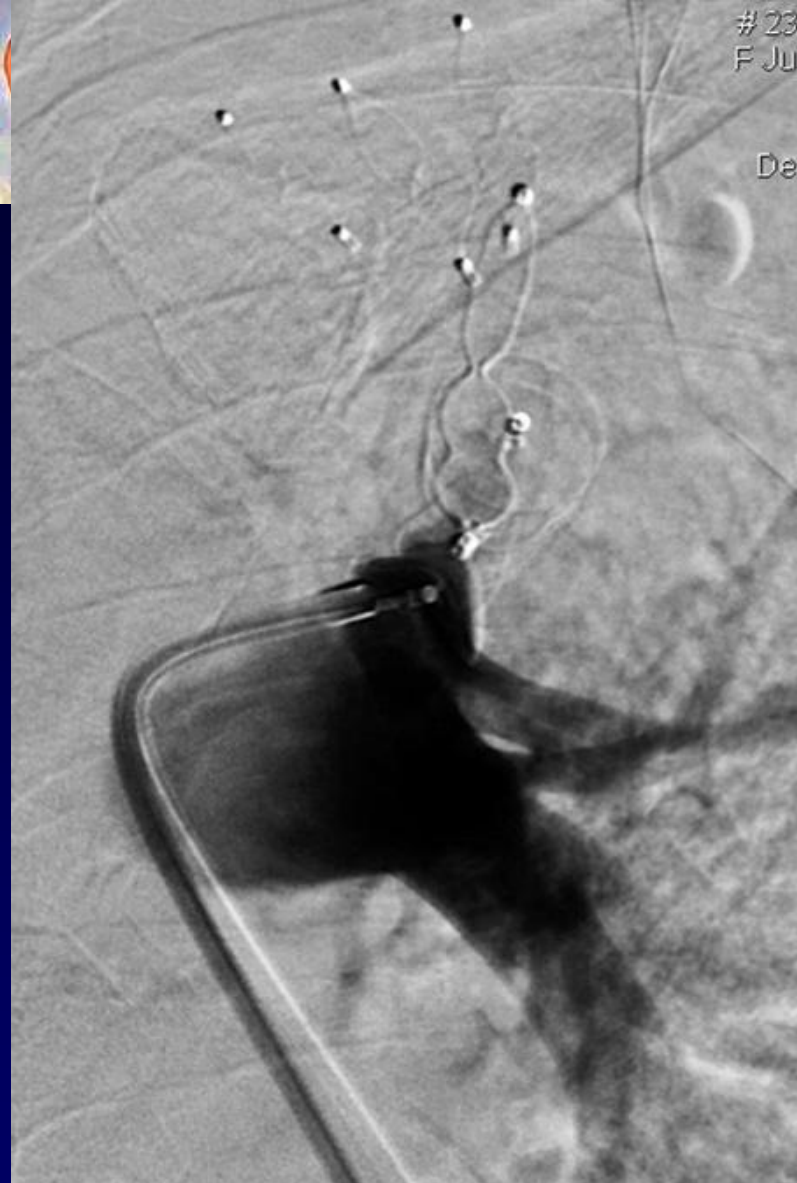

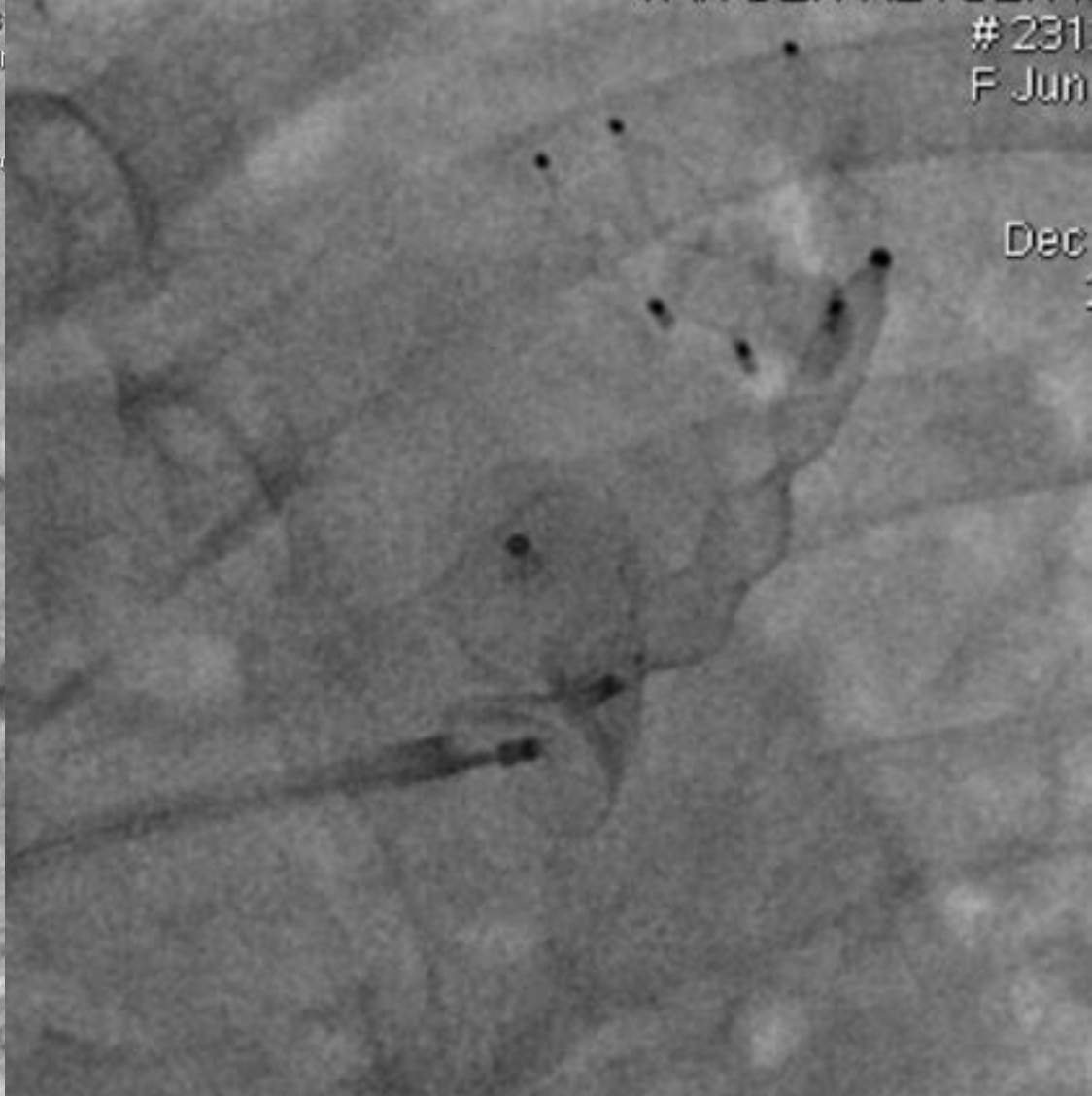

Le dernier plug est de 14 mm de diamètre

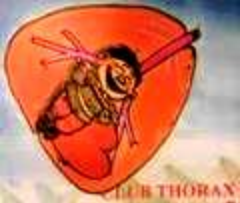

Angio-IRM dynamique (volume / 4 sec)





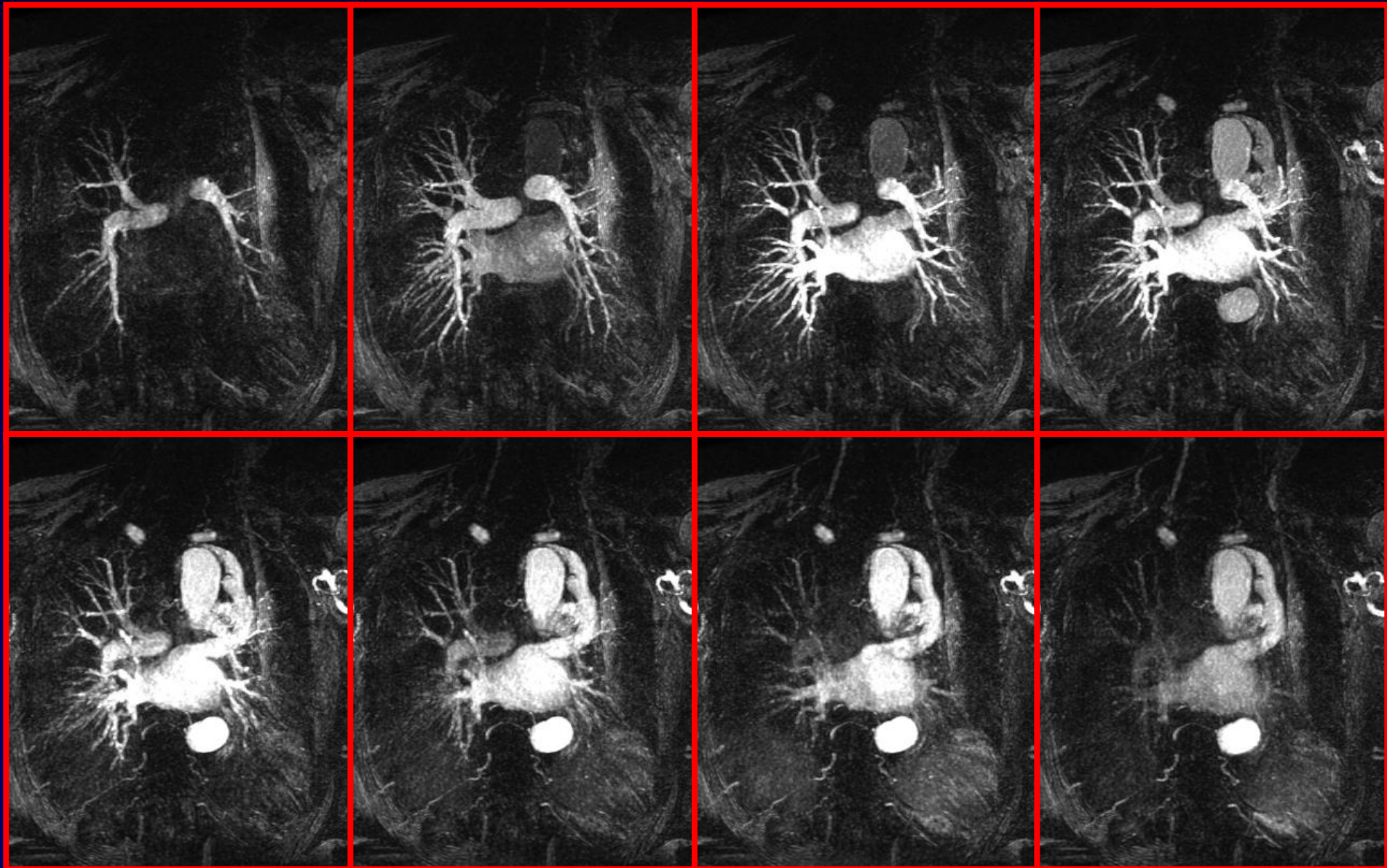

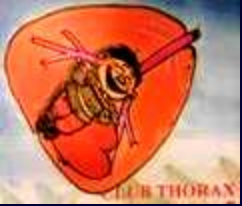

Angio-IRM dynamique (volume / 4 sec)







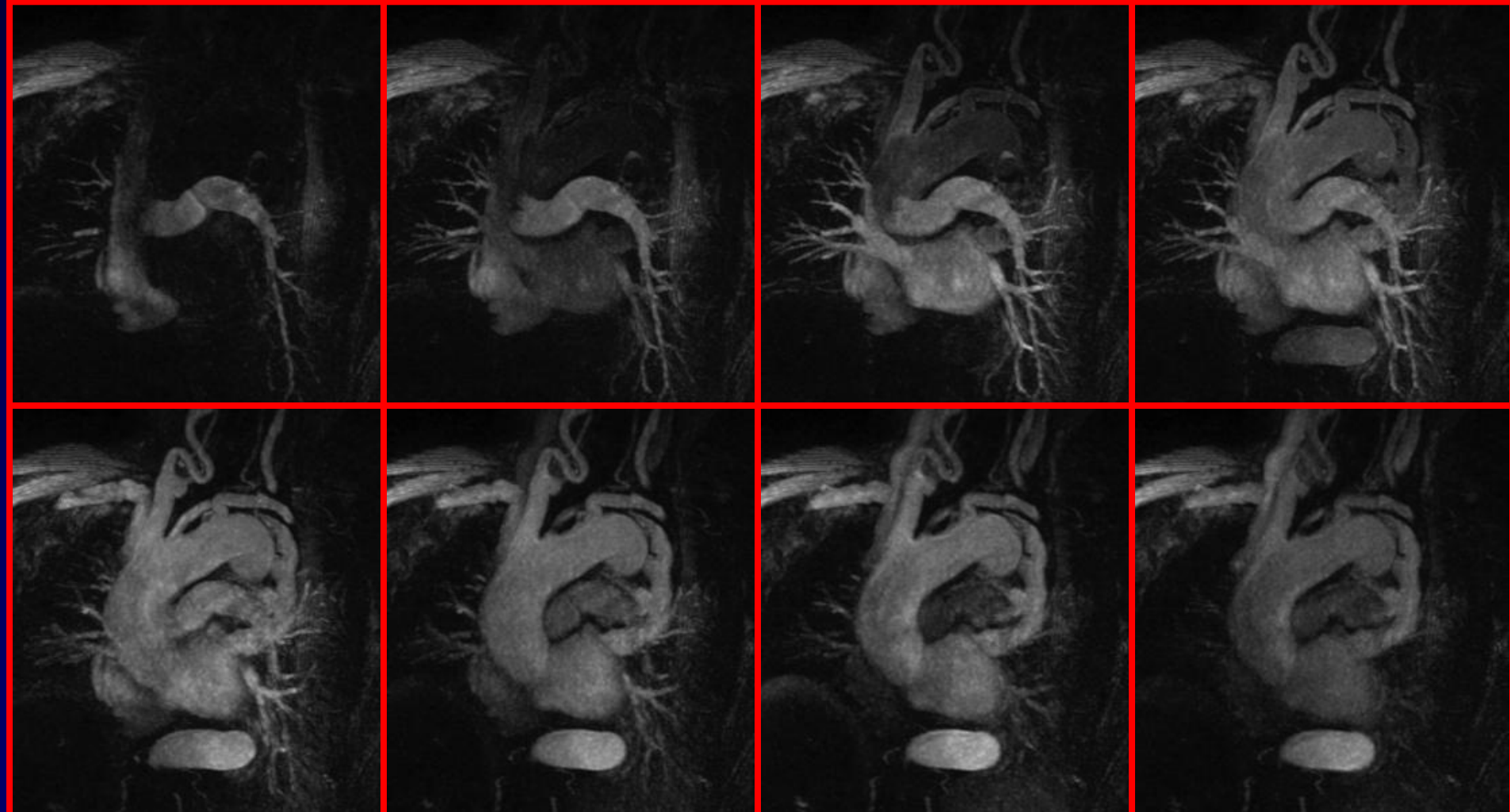

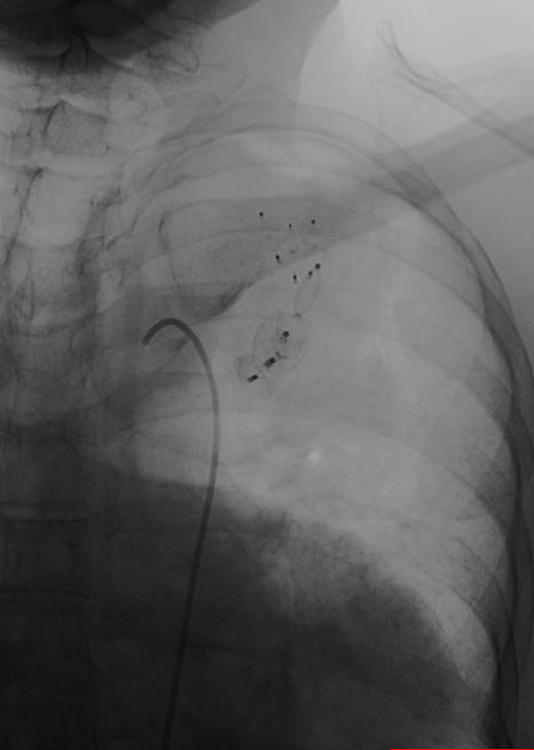

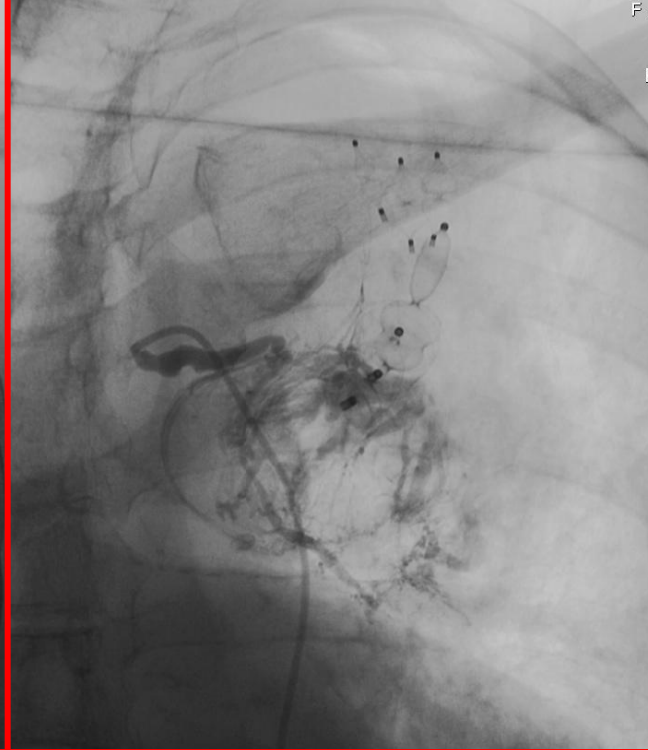

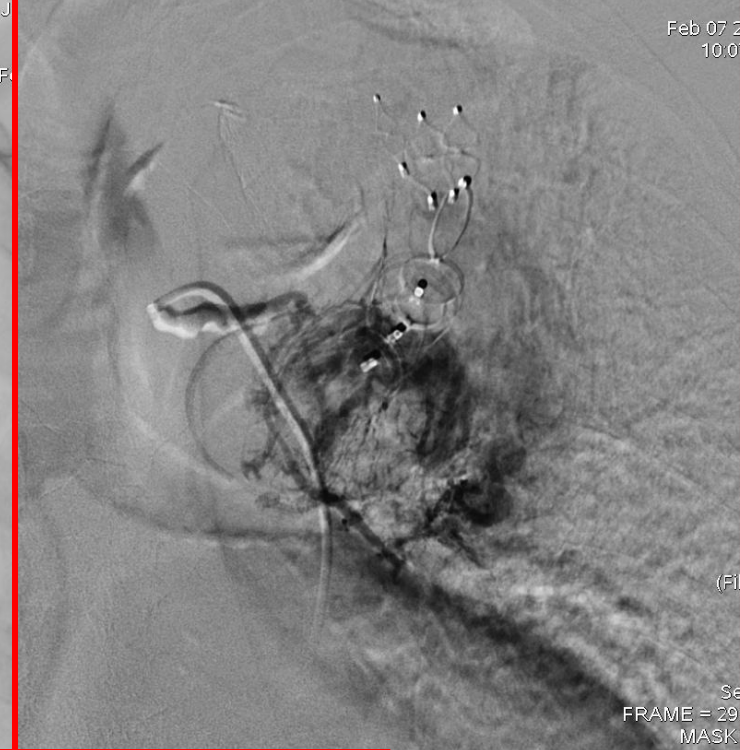

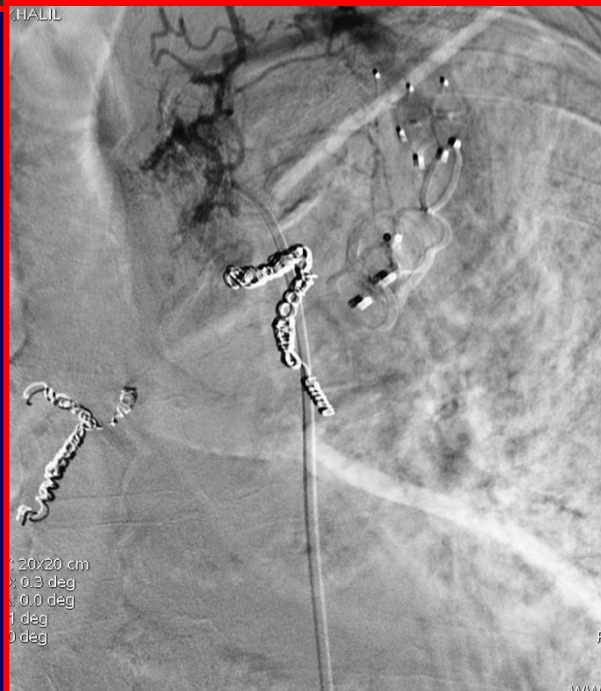

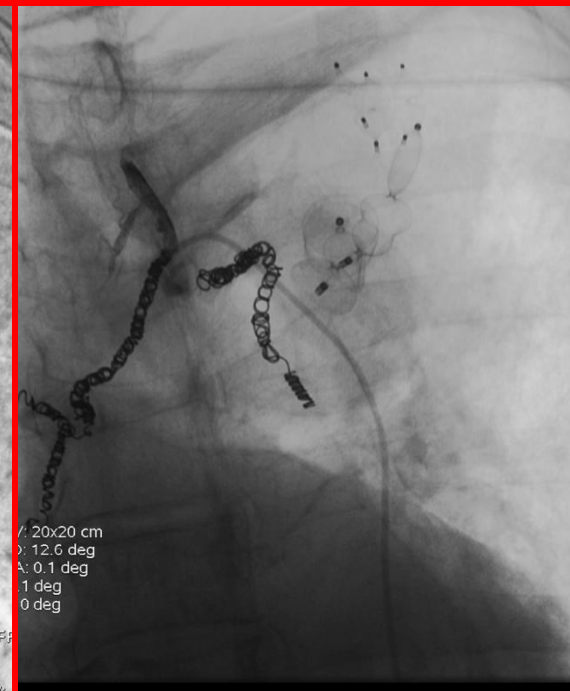

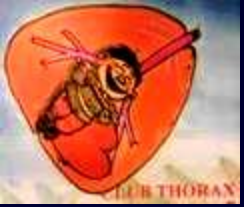

Diagnostic ?



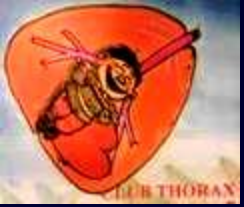

Diagnostic

- Fistule artério-veineuse géante du culmen
- Vaso-occlusion avec réfection du toit de l'AP gauche
- Persistance de la veine de drainage hypertrophiée par la vascularisation systémique